Anterior (palmar) view



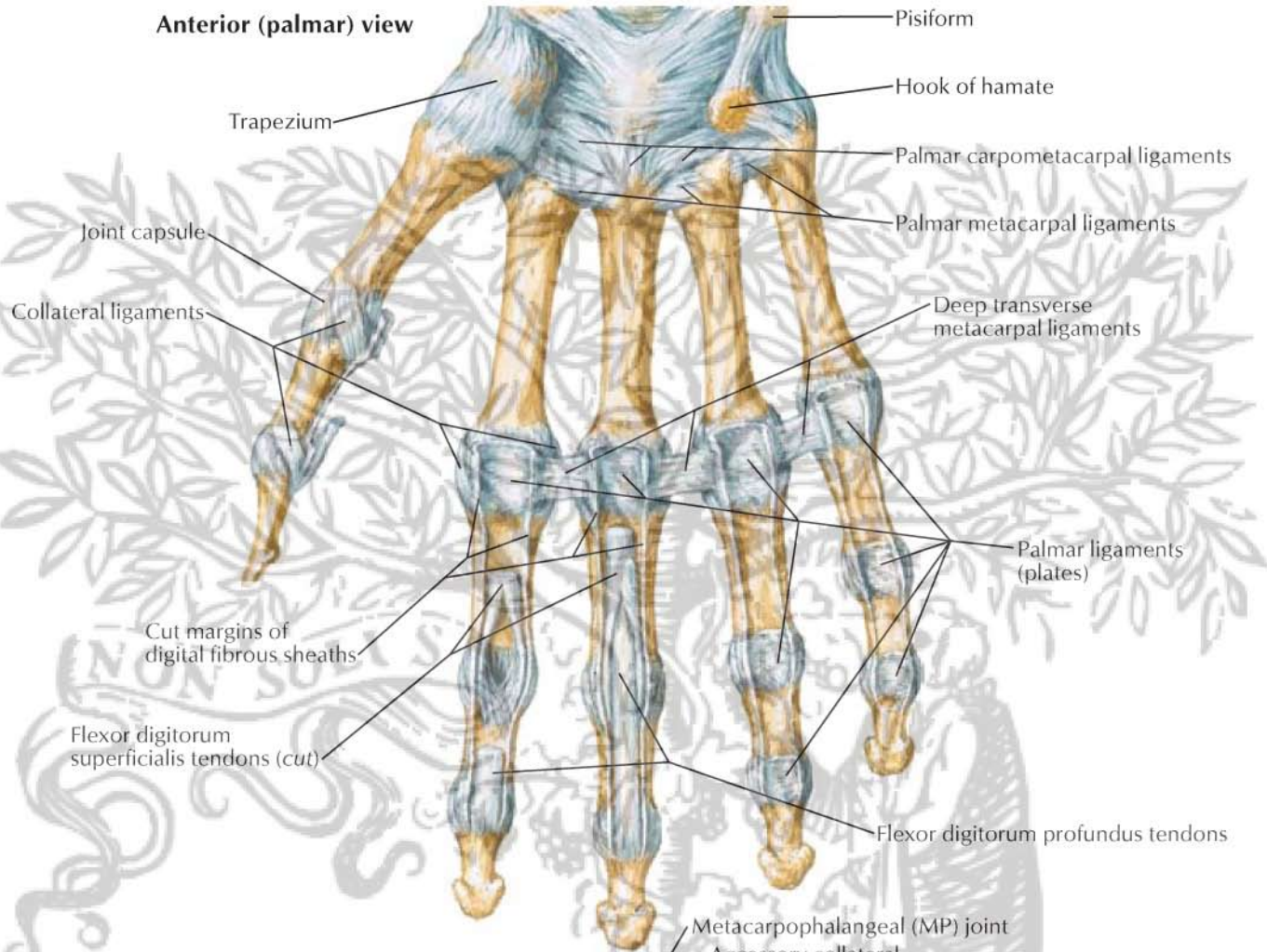

**In extension:
medial view**



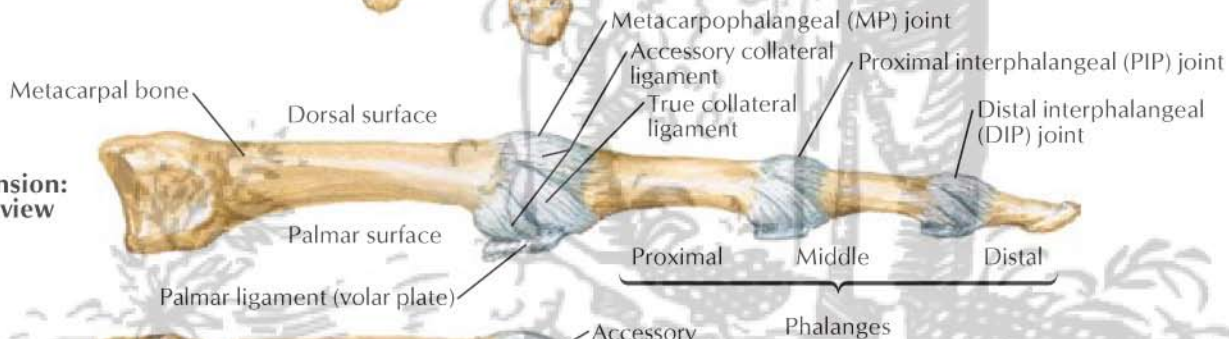

**In flexion:
medial view**



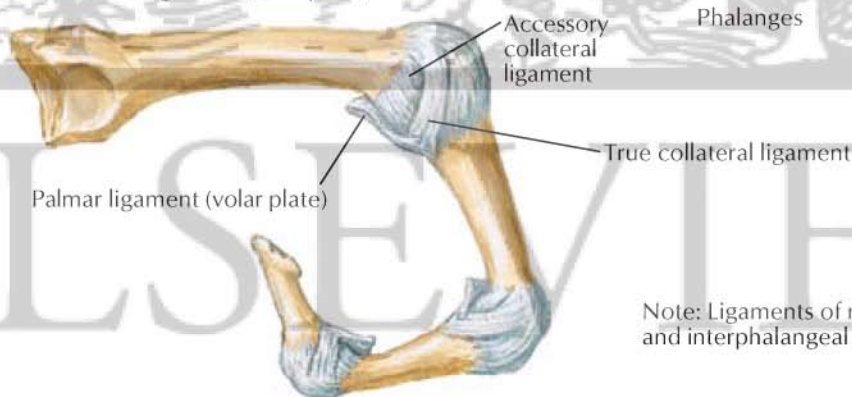

Note: Ligaments of metacarpophalangeal and interphalangeal joints are similar