

Plummer-Vinon syndrome



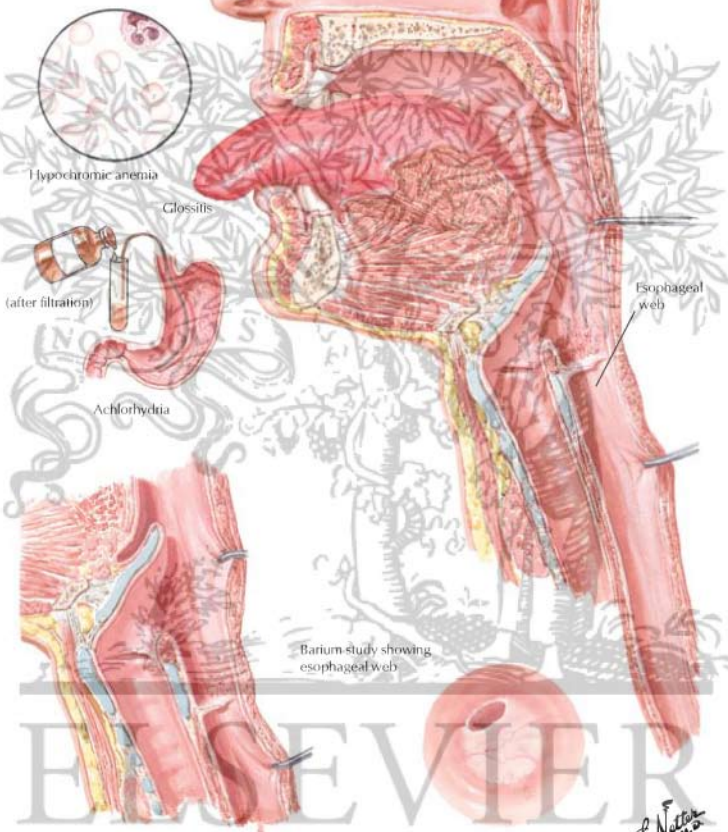

Simple esophageal web without other manifestations of Plummer-Vinon syndrome

Web: Esophagoscopic view

*F. Netter M.D.*