

Axial



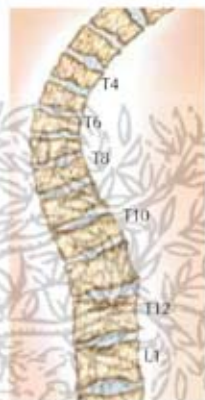

Multiple compression fractures of lower thoracic and upper lumbar vertebrae in patient with severe osteoporosis

Vertebral compression fractures cause continuous (acute) or intermittent (chronic) back pain from midthoracic to midlumbar region, occasionally to lower lumbar region.

Appendicular

Fractures caused by minimal trauma



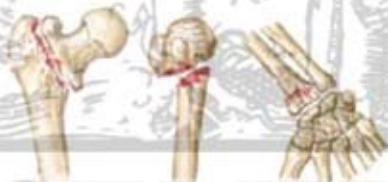

Proximal femur
(intertrochanteric
or intracapsular)

Proximal
humerus

Distal
radius

Most common types