Linear laceration

*f. Netter*



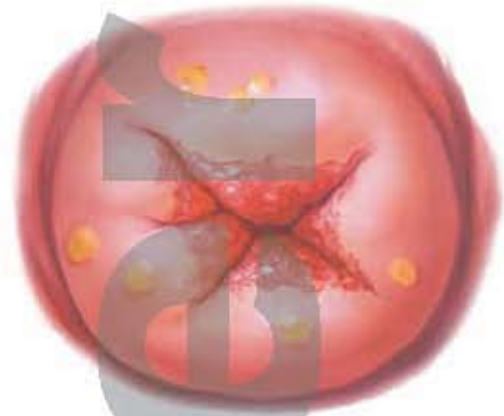

Stellate laceration  
with nabothian cysts

saunders  
ELSEVIER