# Posterior Approach to Elbow Joint



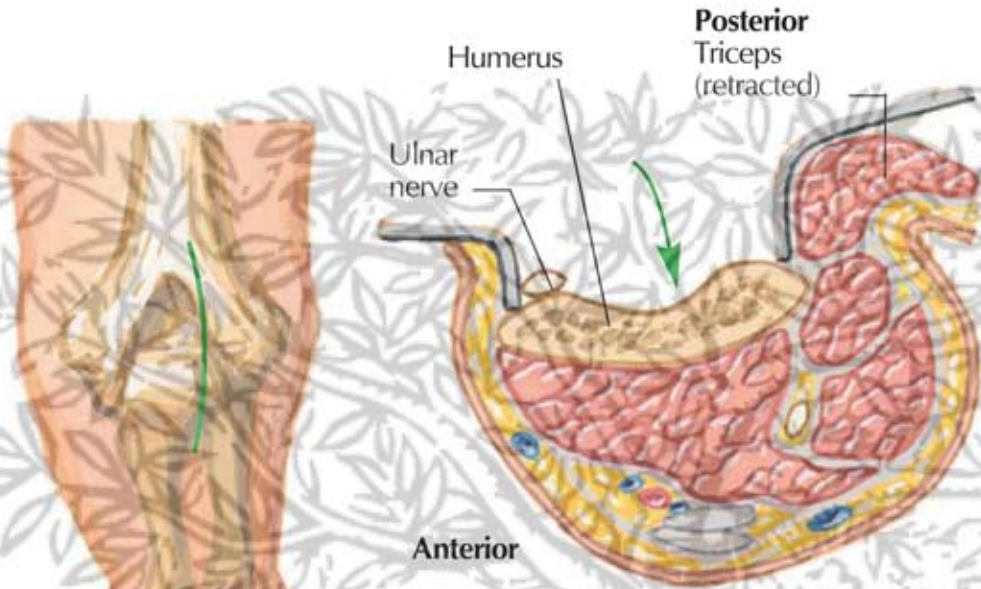

Triceps (retracted)

Ulnar nerve (displaced anteriorly)

Medial epicondyle

Olecranon

Anconeus (retracted)

JOHN A. CRAIG, MD