

Chancre of coronal sulcus



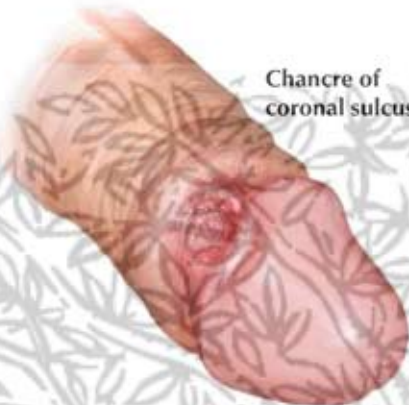

Chancre of glans



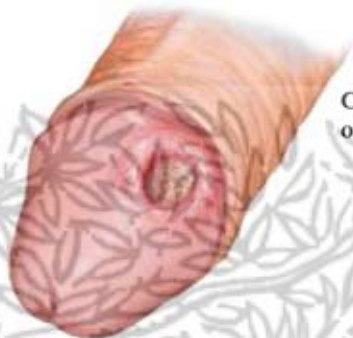

Multiple chancres (shaft and meatus)



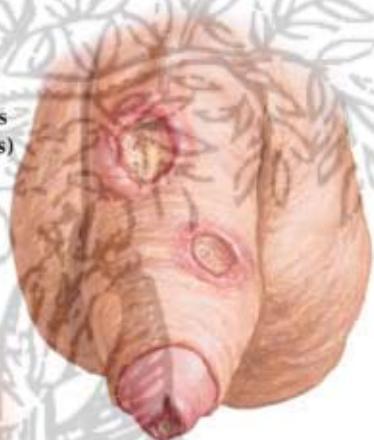

Penoscrotal chancre



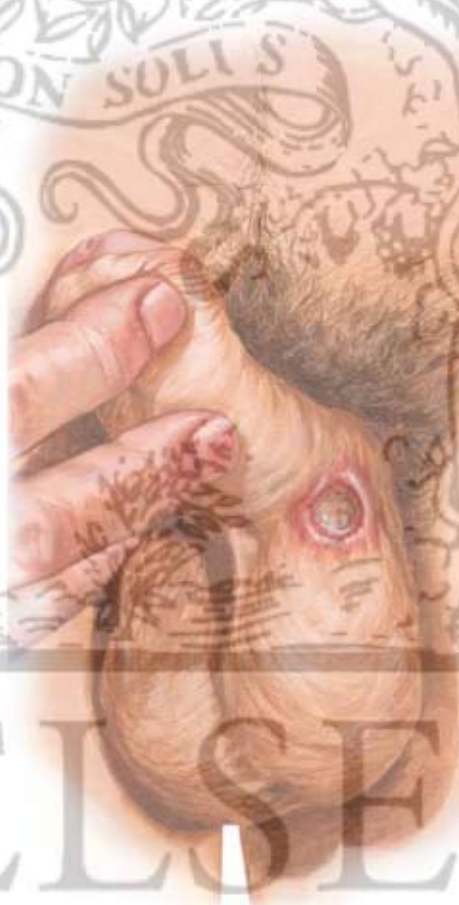

Spirochetes in dark field examination

*F. Netter M.D.*

ELSEVIER