**Right knee in extension:
posterior view**



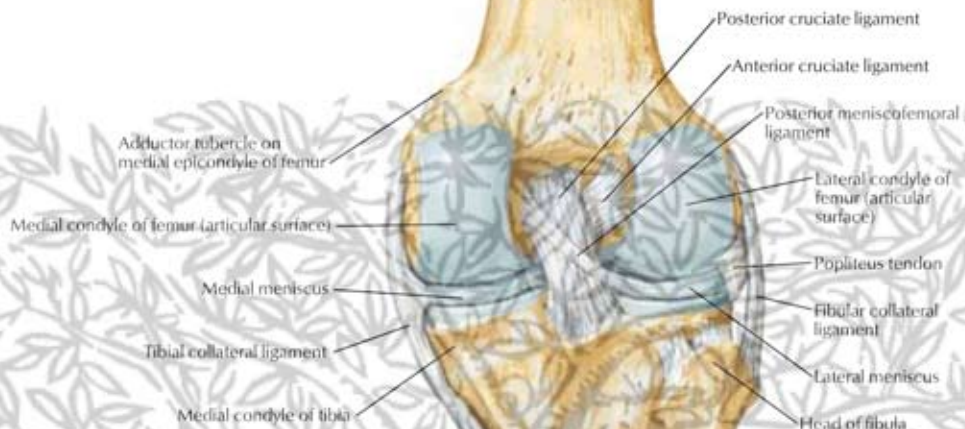

**Posteromedial
compartment**

**Posterolateral
compartment**



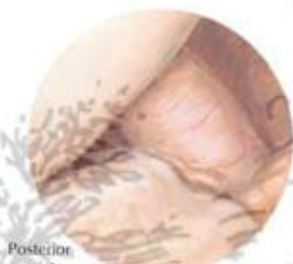

Posterior
cruciate
ligament seen
beyond medial
meniscus



Popliteus
tendon
passing
obliquely
downward



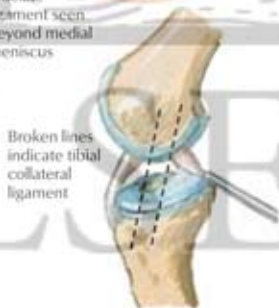

Broken lines
indicate tibial
collateral
ligament

