Atlas (C1): superior view



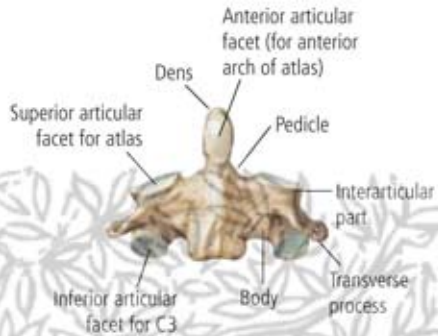

Axis (C2): anterior view



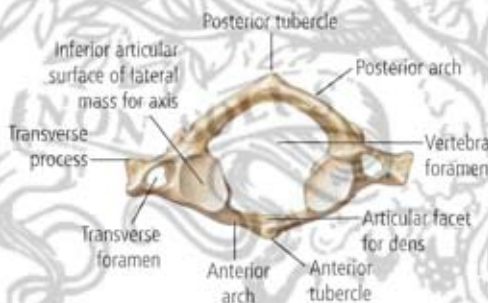

Atlas (C1): inferior view



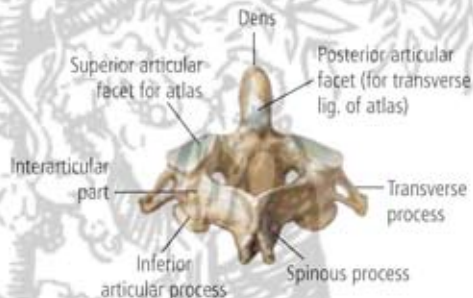

Axis (C2): posterosuperior view



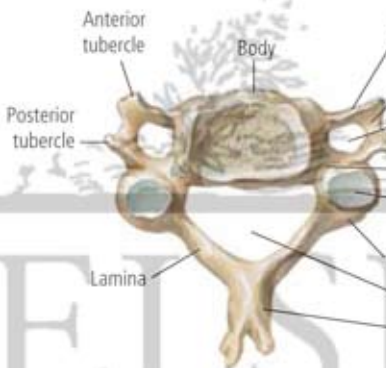

4th cervical vertebra: superior view



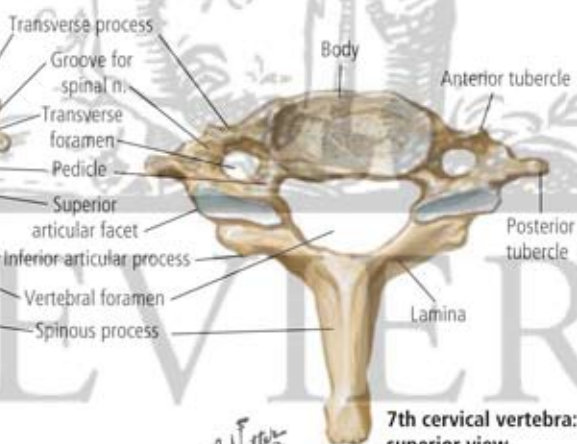

7th cervical vertebra: superior view

F. Netter M.D.