

Hip Joint Involvement in Osteoarthritis

Characteristic habitus and gait



F. Netter M.D.



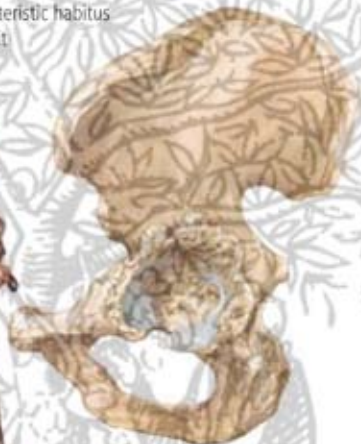

Advanced degenerative changes in acetabulum

Radiograph of hip shows typical degeneration of cartilage and secondary bone changes with spurs at margins of acetabulum



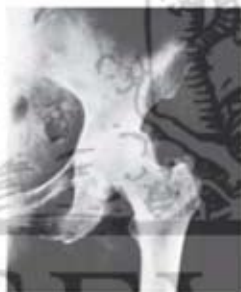

Erosion of cartilage and deformity of femoral head