

Osteoarthritis with acute Heberden Nodes



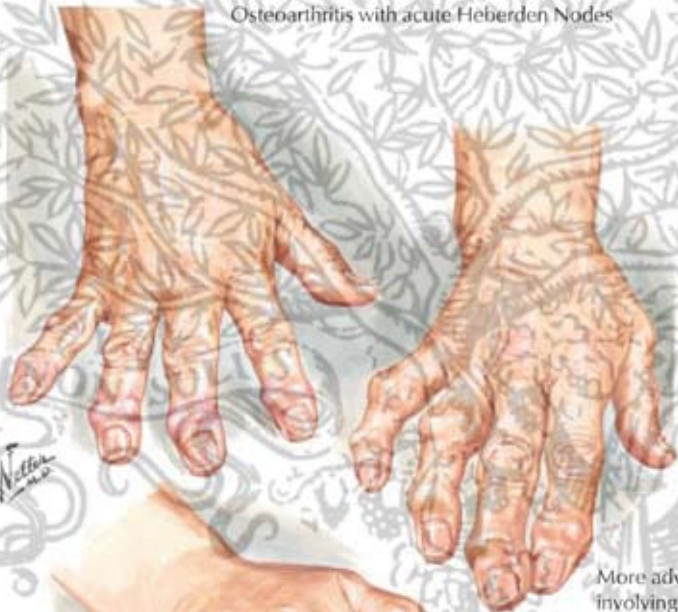

More advanced osteoarthritis involving proximal as well as distal interphalangeal joints



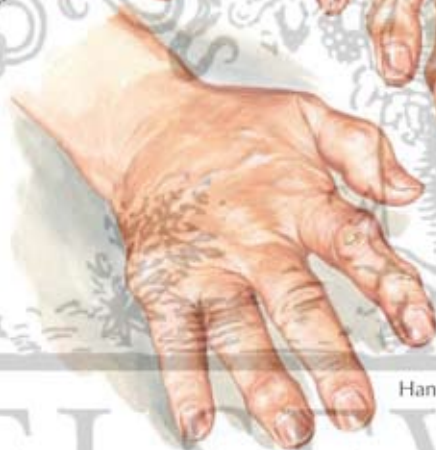

Hand in gout with draining tophi

ELSEVIER