

Soft palate (velum)
Oropharynx
Epithelium of palatine tonsil
Tongue (cut)
Foramen cecum
Persistent thyroglossal duct
Hyoid bone (cut)
Common carotid artery
Parathyroid gland IV
Ultimobranchial body
Pyramidal and lateral lobes of thyroid gland



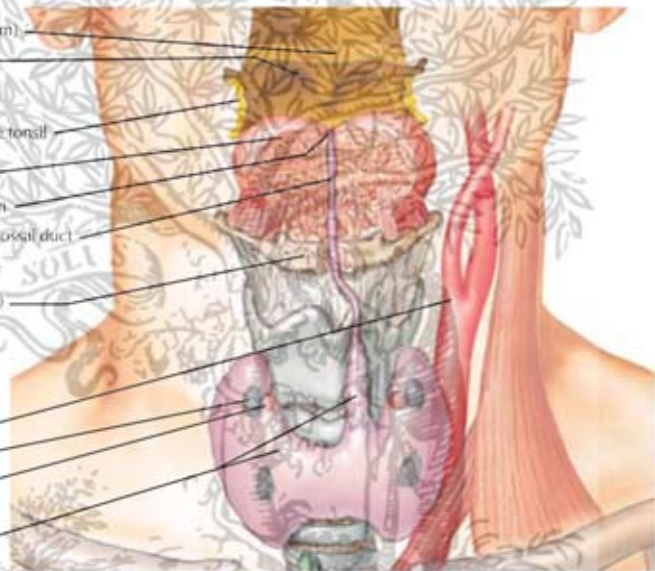

ELSEVIER