



Crush injury of great toe



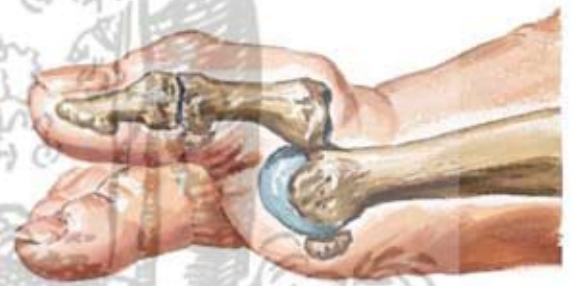

Dorsal dislocation of first metatarso-phalangeal joint

Fractures of the metatarsal bones
1. Comminuted fracture, **2.** Fracture of neck, **3.** Oblique, **4.** Transverse, **5.** Avulsion of tuberosity of 5th metatarsal

ELSEVIER